

Double-Inlet Single Ventricle with Malposed Great Arteries

Paulo Andrade, Danilo Santos, Magna Moreira, Adail Almeida

Hospital UNIMEC - Cardiologia, Vitoria da Conquista, BA - Brazil

A 62-year-old man came to the Echocardiography Service with a history of arterial hypertension and systolic murmur in the mitral area. At the subsequent evaluation, the patient reported dyspnea and fatigue on moderate exertion, but without an impact on social life. Peripheral oxygen saturation at rest ranged from 95% to 98%; extremities were warm and perfused, with no signs of peripheral hypoperfusion; cyanosis and digital clubbing were absent.

The echocardiogram disclosed a case of levocardia, with the presence of a double-inlet single ventricle with transposition of the great arteries (Figures 1, 2 and 3), with *situs solitus*, enlargement of the atrial chambers associated with significant mitral regurgitation due to annulus dilatation.

The anatomical preservation of the two atrioventricular valves was observed, as shown in Figure 1. It was not

Keywords

Transposition of great vessels/ surgery; Mitral Valve Insufficiency; Diagnosis, Imaging; Echocardiography, Doppler/methods; Aged.

Mailing Address: Paulo Yuri Andrade •

Hospital UNIMEC - Cardiologia - Rua Goes Calmon, 284. Postal Code 45028-706, Vitoria da Conquista, BA – Brazil E-mail: yurimed1@hotmail.com

DOI: 10.5935/abc.20190160

possible to define the type of ventricle from a morphological perspective, but increased dimensions and moderate contractile dysfunction were observed. The presence of pulmonary stenosis with a maximum gradient of 56 mmHg was observed, as depicted in Figure 4.

The single ventricle refers to an uncommon condition that corresponds to 1.5% of congenital heart diseases, in which a single pumping chamber receives the inflow of the two atria, ^{1,2} being uncommon in oligo- or asymptomatic elderly individuals, without previous surgical correction. A second rudimentary chamber may be present, but there is no functional entry. ¹ Based on the morphology, location and the trabeculation pattern of the pumping and rudimentary chambers, the heart is referred to as right, left or undetermined univentricular heart, ³ as in the present report. The most common form of single ventricle is the left ventricular type, where the ventricle connections are variable; ⁴ in this case, there was also transposition of the large vessels.

The echocardiography was essential for the diagnosis of double-inlet single ventricle, but it is not always possible to establish the type of ventricle, i.e., whether it is right or left, since it becomes difficult to be certain there is no second rudimentary ventricle. In these cases, magnetic resonance imaging is required for diagnostic complementation.

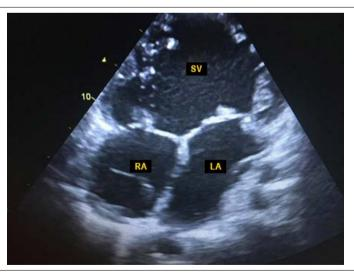

Figure 1 – Transthoracic echocardiography: apical view, showing single ventricle and no evidence of recorded interventricular septal tissue. 254x190mm (96x96 DPI).

Imagem

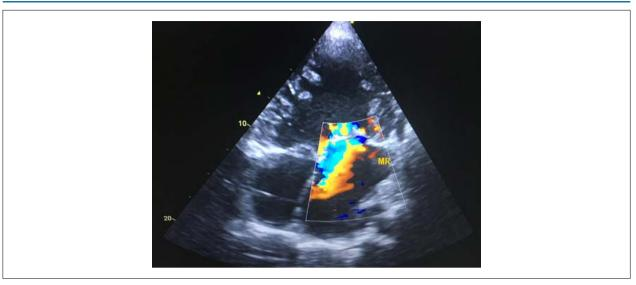

Figure 2 - Transthoracic echocardiography: apical view, demonstrating two atrioventricular valves, interatrial septum and mitral regurgitation. 361x270mm (72x72 DPI).

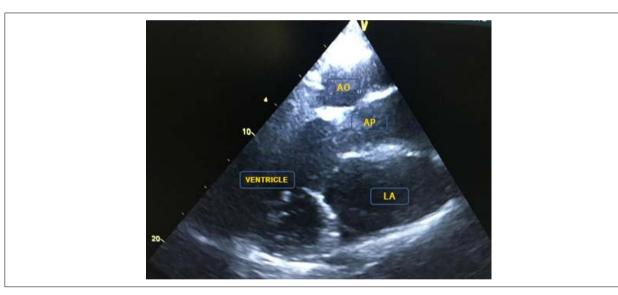

Figure 3 – Long axis, parasternal view showing the transposition of the great arteries. 254x190mm (96x96 DPI).

Author contributions

Conception and design of the research: Andrade P; Acquisition of data: Almeida A; Analysis and interpretation of the data: Santos D, Moreira M.

Potential Conflict of Interest

No potential conflict of interest relevant to this article was reported.

Sources of Funding

There were no external funding sources for this study.

Study Association

This study is not associated with any thesis or dissertation work.

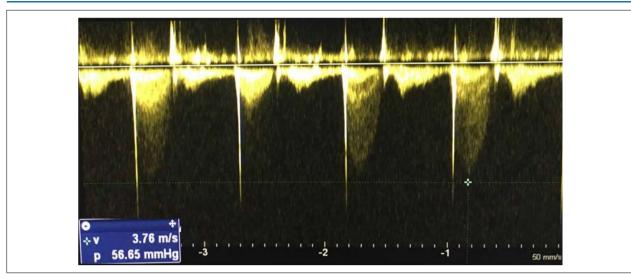

Figure 4 – Pulmonary gradient. 254x190 mm (96x6 DPI).

References

- Emrecan Bilgein, Kestelli Mert, Yilik Levent, Lafçi Banu, Özsöyler Ibrahim, Gürbüz Ali et al. Um sistema de ventrículo pulmonar produzindo pressão pulsátil em único ventrículo: modelo experimental. Rev Bras Cir Cardiovasc. 2006;21(3):324-7.
- Mozaffarian D, Benjamin EJ, Go AS, Arnet DK, Blaha MJ, Cushman M, et al. heart disease and stroke statistic - 2016 Update: A report from the american heart association. Circulation. 2016;13(4):e38-360.
- 3. Fernandez Pineda L, Cazzaniga M, Villagra F, Diez Balda JI, Daghero F, Herraiz Sarachaga I.. La operacion de Glenn en 100 casos con cardiopatias congenitas complejas: factores determinantes del resultado quirurgico. Rev Esp Cardiol. 2001; 54(9):1061-74.
- Checchia P, McGuire J, Morrow S, Daher N, Huddieston C, Levy F. Risk assessment scoring system predicts survival following the norwood procedure Pediatr Cardiol. 2006;27(1):62 (2006) 27:62.

