

A Large Cardiac Metastasis of a Parathyroid Tumour Presenting with Ventricular Tachycardia

Rita Ilhão Moreira,¹ Sílvia Aguiar Rosa,¹ Ana Galrinho,¹ Nuno Jalles Tavares,² Rui Cruz Ferreira¹

Hospital Santa Marta - Centro Hospitalar Lisboa Central – Cardiologia,¹ Lisboa – Portugal

Hospital CUF Infante Santo – Imagem,² Lisboa – Portugal

A 81-years old woman was admitted after an episode of ventricular tachycardia with hemodynamic instability converted after electrical cardioversion (Figure 1). Past medical history was significant for poorly differentiated squamous cell carcinoma of left parathyroid, diabetes and hypertension.

Echocardiogram revealed a large mass in the right ventricle prolapsing into the right atrium and a moderate pericardial effusion (Figure 2, Video 1).

Cardiac magnetic resonance demonstrated a large infiltrative mass occupying almost the entire right ventricle cavity, slightly hypointense in T1 weighted images (image not available), hyperintense in T2 weighted images, with heterogeneous early and late gadolinium enhancement (Figure 3). These findings suggested cardiac sarcoma or metastasis.

On histopathological investigation performed with catheter biopsy, there were malignant cells positive for CK5/6 and p63 and negative for oestrogens consistent with a cardiac metastasis from a squamous cell carcinoma.

The primary malignancies most commonly metastasizing to the heart are breast cancer, lung cancer, leukaemia, and melanoma.¹ Distant metastasis of head and neck tumours are highly unusual, especially of parathyroid.² Generally, patients with distant metastases are considered to be inoperable, and only palliative treatments, such as chemotherapy or irradiation of a tumour, are indicated.³ Although infrequently, ventricular arrhythmia can be the initial presentation of a cardiac metastasis.^{4,5} We report a rare case of cardiac metastasis from a poorly differentiated squamous cell carcinoma of parathyroid presenting with ventricular arrhythmia.

Author contributions

Acquisition of data and analysis and interpretation of the data: Moreira RI, Rosa SA, Galrinho A, Tavares NJ; writing of the manuscript: Moreira RI, Rosa AS; critical revision of the manuscript for intellectual content: Ferreira RC.

Potential Conflict of Interest

No potential conflict of interest relevant to this article was reported.

Sources of Funding

There were no external funding sources for this study.

Study Association

This study is not associated with any thesis or dissertation work.

Keywords

Carcinoma, Squamous Cell; Neoplasms Metastasis; Parathyroid Neoplasms; Arrhythmias, Cardiac; Diagnosis, Imaging; Echocardiography/methods; Neoplasms Metastasis/therapy.

Mailing Address: Rita Ilhão Moreira •

Hospital Santa Marta - Cardiologia - Rua de Santa Marta, 1169-024
Lisboa – Portugal

E-mail: ritailhaomoreira@gmail.com

Manuscript received July 18, 2018, revised manuscript September 10, 2018, accepted October 01, 2018

DOI: 10.5935/abc.20180255

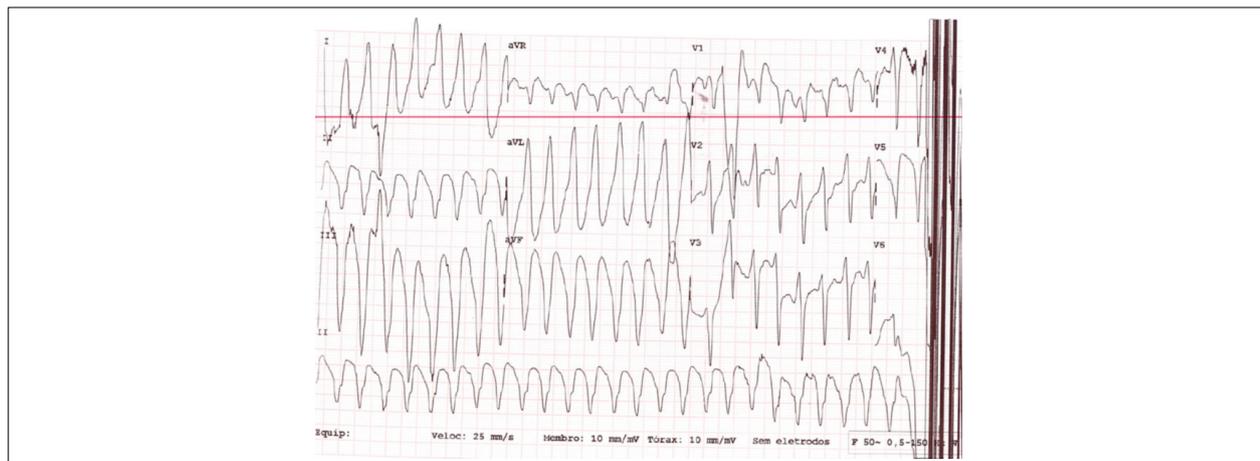

Figure 1 – Twelve-lead electrocardiogram: Ventricular tachycardia with left bundle branch block morphology and superior and leftward axis consistent with a right ventricular origination of a tumour.

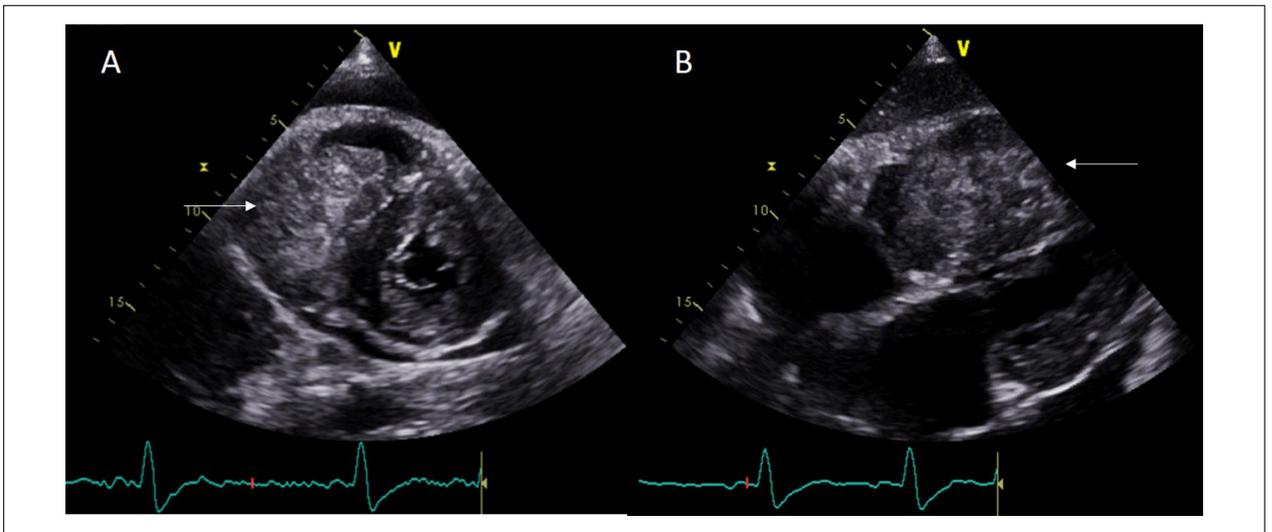

Figure 2 – Transthoracic echocardiogram: Large mass in the right ventricle prolapsing into the right atrium in parasternal short axis view (panel A) and subcostal view (panel B). 230x99mm (150 x 150 DPI).



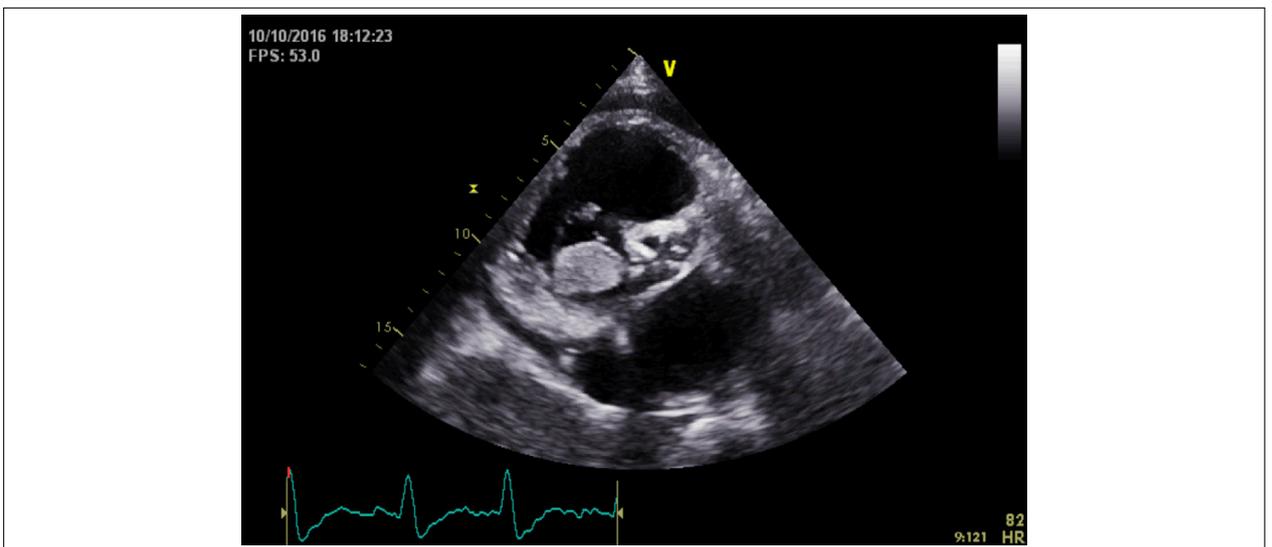

Vídeo 1 –

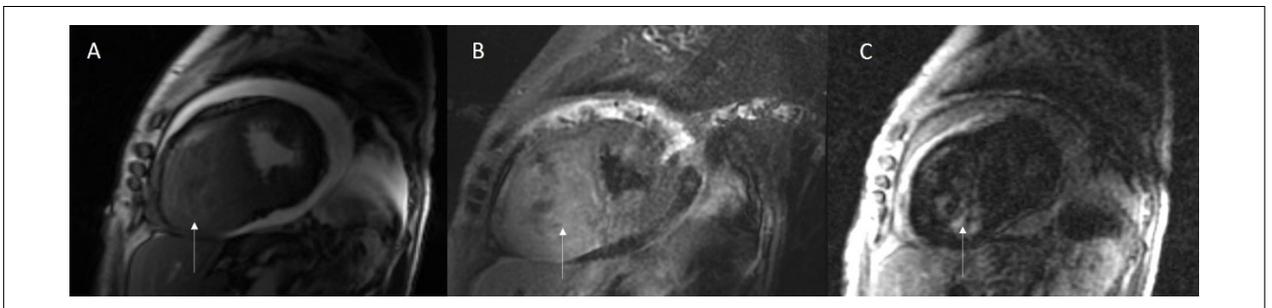

Figure 3 – Cardiovascular Magnetic Resonance: Steady-state free precession imaging, in short axis view, documenting right ventricular mass (panel A); T2 weighted images showing mass with higher signal intensity compared to myocardium, in short axis view (panel B); Late gadolinium enhancement, acquired 10 minutes after gadolinium intravenous administration, showing a heterogeneous uptake of the mass, in short axis view (panel C). 328x78mm (150 x 150 DPI).

References

1. Bussani R, De-Giorgio F, Abbate A, Silvestri F. Cardiac metastases. *J Clin Pathol.* 2007;60(1):27-34.
2. Kavanagh MM, Janjanin S, Prgomet D. Cardiac metastases and a sudden death as a complication of advanced stage of head and neck squamous cell carcinoma. *Coll Antropol.* 2012;36(Suppl 2):19-21.
3. Haigentz M, Hartl DM, Silver CE, Langendijk JA, Strojan P, Paleri V, et al. Distant metastases from head and neck squamous cell carcinoma. Part III. Treatment. *Oral Oncol.* 2012;48(9):787-93.
4. Ibars S, Anguera I, Gusi G, Guillaumet E, López L, Guma JR, et al. Myocardial metastases presenting as ventricular tachycardia. *J Electrocardiol.* 2007;40(4):365-7.
5. Dias RR, Fernandes F, Ramires FJA, Mady C, Albuquerque CP, Jatene FB. Mortality and embolic potential of cardiac tumors. *Arq Bras Cardiol.* 2014;103(1):13-8.



This is an open-access article distributed under the terms of the Creative Commons Attribution License