Image



Simultaneous Dual Coronary Fistulas

Ioannis Ntalas, 1 John B. Chambers, 1 Júlia Karády, 1,2 Ronak Rajani 1

Department of Cardiology - St Thomas' Hospital - Guy's and St Thomas' NHS Foundation Trust, London, United Kingdom¹ MTA-SE Cardiovascular Imaging Research Group - Heart and Vascular Center - Semmelweis University, Budapest, Hungary²

A 61-year-old man with type II diabetes mellitus was referred with breathlessness on exertion. On auscultation, there was a continuous ejection systolic murmur on the left upper sternal border. Transthoracic echocardiography showed a dilated vessel in aortic wall in the parasternal long axis view (Figure 1A) and a spherical lesion in the apical 4-chamber view (Figure 1B). A coronary computed tomographic angiographic (CTCA) study revealed a dilated and ectatic right coronary artery (RCA). It arose from the ascending aorta at the 12 o'clock position and followed a tortuous course around the right sided atrioventricular groove before passing into the basal inferoseptum draining into the base of the right ventricle. An additional fistulous connection could be detected between the posterior descending artery of the RCA and the left anterior descending artery (LAD-RCA fistula) (Figure 1G,H,I). After a normal dobutamine stress echocardiogram, a decision for continued medical therapy was taken.

Keywords

Systolic Murmurs; Echocardiography; Computed Tomography Angiography.

Mailing Address: Ioannis Ntalas •

Department of Cardiology, St Thomas' Hospital, Westminster Bridge, Lambeth, SE1 7EH, London, UK E-mail: loannis.Ntalas@gstt.nhs.uk, dr.ntalas@gmail.com Manuscript received May 29, 2017, revised manuscript July 06, 2017, accepted

DOI: 10.5935/abc.20180057

Primary coronary artery fistulas (CAF) are rare congenital communications between one or more coronary arteries and a cardiac chamber or a great vessel. The RCA represents the most frequent site of origin of CAF in 60% of cases followed by the left coronary artery in 35% while two CAF are uncommon (< 5%).

The current case demonstrates the utility of CTCA in elucidating otherwise unusual transthoracic echocardiographic appearances.

Author contributions

Conception and design of the research and analysis and interpretation of the data: Ntalas I, Chambers JB, Karády J, Rajani R; Acquisition of data: Ntalas I, Karády J, Rajani R; Writing of the manuscript: Ntalas I, Rajani R; Critical revision of the manuscript for intellectual content: Ntalas I, Chambers JB, Karády J, Rajani R.

Potential Conflict of Interest

No potential conflict of interest relevant to this article was reported.

Sources of Funding

There were no external funding sources for this study.

Study Association

This study is not associated with any thesis or dissertation work.

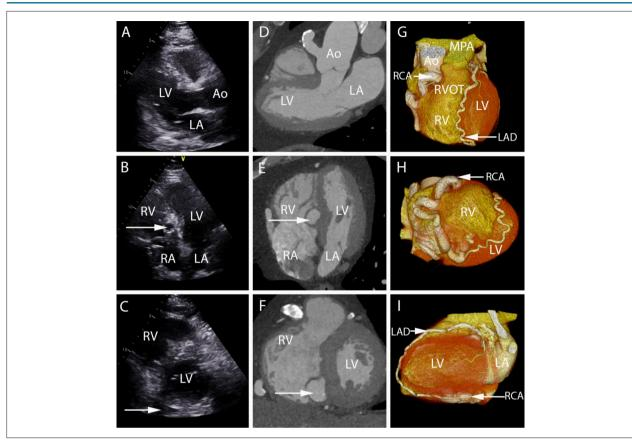

Figure 1 – A-C) show the parasternal long axis (1A), apical 4-chamber (1B) and short axis (1C) TTE views of the left ventricle. The white arrow shows the presence of a spherical structure in the 4-chamber view and a dilated blood vessel in the short axis view. D-F) show the corresponding CTCA appearances of these findings in the same "echocardiographic views". G) shows the 3D volume rendered image of the heart with dilated and tortuous RCA and LAD. H) shows the anatomical connection of the RCA fistula to the base of the inferior RV and a continuation of the PDA to the LAD and I) shows the LAD to PDA continuation. LV: left ventricle; RV: right ventricle; LA: left atrium; RA: right atrium; Ao: aorta; MPA: main pulmonary artery; RVOT: right ventricular outflow tract; TTE: transthoracic echocardiogram; CTCA: cardiac computed tomography angiography; RCA: right coronary artery; LAD: left anterior descending artery; PDA: posterior descending artery.